

Document No	RP.16.09
Dok. Yayın Tarihi	31.03.2017
Revision No	01
Revision Date	28.06.2022
Page	1 / 1



### Background

**Female, 17 years old.**

Non-smoker.

Non-contributory medical history.

-Metrosan-Ligamed Posterior Polyaxial Spine Stabilization Screw 5,5x35/ 5,5x40/ 5,5x45

-Metrosan-Ligamed Polyaxial reduction screw 5,5x35/ 5,5x40/ 4,5x30/ 4,5x25

-Metrosan-Ligamed Titanium Rod 55x450mm

products were used in the patient who was diagnosed with scoliosis due to the deformity in the spine

**Case performed by Doç. Dr. Mehmet ÇETİNKAYA**

### CASE STUDY

#### 1. Initial radiological view.



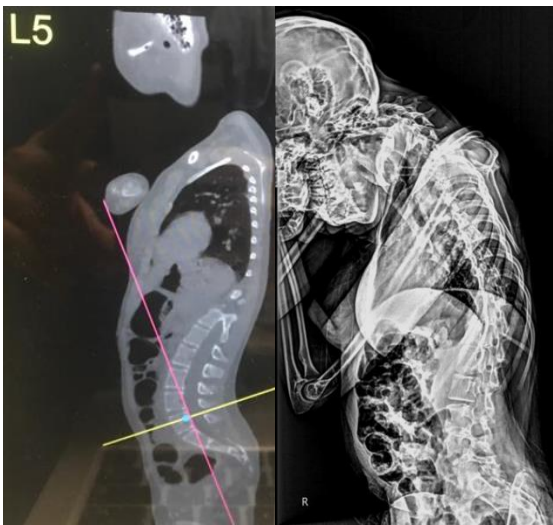

#### 2. MetroSan-Ligamed Posterior Polyaxial Spine Stabilization Screws, Titania Polyaxial Reduction Screw and Titanium Rod product was used with surgical intervention to treat scoliosis.



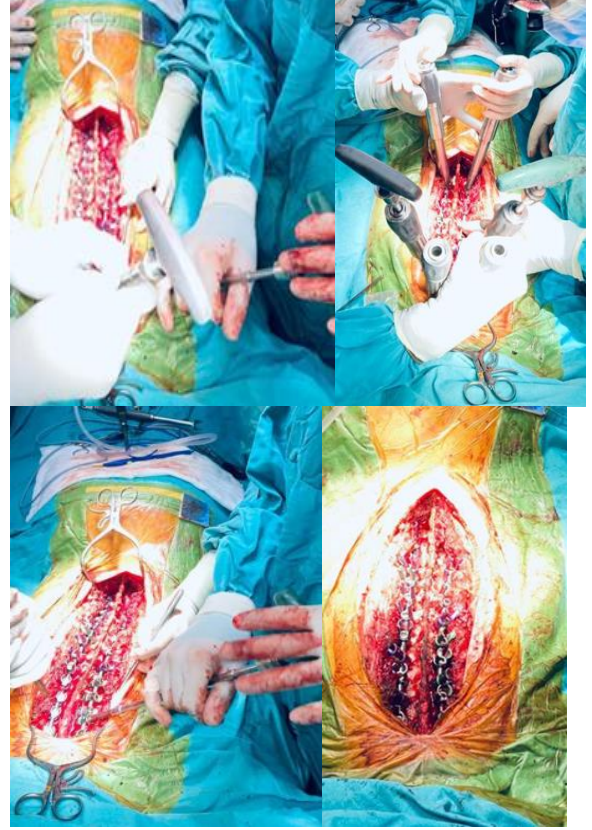

#### 3. Final radiological view.



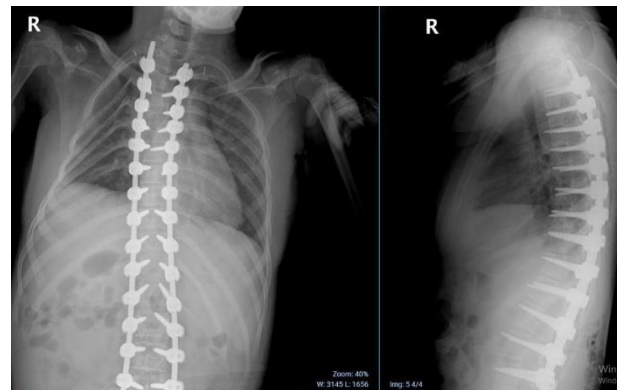

**BONEGRAFT BİYOLOJİK MALZEMELER SAN. VE TİC.**

**A.Ş.**

Erzene Mahallesi Ankara Cad. No:172/67

Ege Üniversitesi Sit İdege Teknoloji

Geliştirme Bölgesi BORNOVA / İZMİR /

TÜRKİYE

[www.bonegraft.com.tr/](http://www.bonegraft.com.tr/) •

[info@bonegraft.com.tr](mailto:info@bonegraft.com.tr)